An Efficient Machine Learning Methodology for Liver Computerized Tomography Image Analysis

Venkateswarlu Gavini^{#1}, G.R. Jothi Lakshmi^{*2}, Md Zia Ur Rahman^{#3}

¹Research Scholar, Department of ECE, Vels Institute of Science, Technology& Advanced Studies(VISTAS Deemed to be University), Pallavaram-600117, Chennai, Tamil Nadu., India

²Associate Professor, Department of ECE, Vels Institute of Science, Technology& Advanced Studies(VISTAS Deemed to be University), Pallavaram-600117, Chennai, Tamil Nadu., India

³Depatment of ECE, KoneruLakshmaiha Educational Foundation (K L Deemed to be University), Green Fields, Vaddeswaram, Guntur-522502, A.P., India.

mdzr@kluniversity.in

Abstract - A disease that can decrease the performance of a liver and influence the execution method of hormone, protein, and nutrients in the human body is known as liver disease. This liver segmentation will be a very useful technique in computer-based liver disease diagnosis as well as in surgery planning. The abdominal CT (computerized tomography) scan will be used to identify the liver disease. This scan technique will generate images of organs with better quality and accuracy than the conventional x-ray photo method. The Abdominal CT- Scan is unable to capture the images of the heart with a better resolution and accuracy. To generate liver locations in the segmentation method, an algorithm called watershed transform will be used. These locations are useful in determining the objects by background. The binary threshold technique will be used in further image segmentation, which will help to separate the image of the liver from the object. Finally, the percentage of the affected liver area will be determined by using calculations. The image quality of the abdominal CT scan will be effectively enhanced by using an adaptive filter. A deep learning method comprises the transfer function and will be managed by changed parameters. Here all these parameters will be adjusted based on the optimization process. The liver affected or disease area will be used as radiology in the analysis of doctors. So the watershed method using an adaptive filter will be used for the detection of liver disease using an abdominal CT scan.

Keywords — *Abdominal CT-Scan, watershed, Liver, images, Adaptive filter, binary threshold.*

I. INTRODUCTION

One of the essential body organs is the liver that outlines a noteworthy obstruction between the gastrointestinal types of blood. It has plenty of toxic substances and antigens. This liver infection can decrease liver task and influence the generation method of the hormone, polypeptide, and nutrients in the body of a human. This liver segmentation will be a very useful technique in computer-based liver disease diagnosis as well as in surgery planning. Liver disease has hepatitis B, and hepatitis C infection contaminations, alcoholic liver disease. nonalcoholic greasy liver sickness, and related cirrhosis, liver disappointment, and hepatocellular carcinoma are essential drivers of death [1]. The primary motivation behind this examination is to explore which characteristics are significant for the compelling conclusion of liver issues by playing out the Artificial Intelligence approach dependent on the blend of Stability Selection and Random Forest strategies. So as to produce more exactness, the data set was adjusted by using the Random Under-Sampling strategy.

Significant ones in every attribute were recognized by using the Stability Selection strategy, which was performed on subdatasets, which were gotten with 5 overlay cross-approval method. By sending these datasets to the Random Forest calculation, the presentation of the proposed approach was performed inside the edge of precision and delicate measurements [3]. The test results plainly show that the Random Under-Sampling strategy can conceivably improve the exhibition of the blend of Stability Selection and Random Forest techniques in artificial intelligence. The combination of these strategies gives new points of view to the determination of this infection and other clinical sicknesses. Liver, otherwise called hepatic, liver involves a wide scope of complex capacities that influence it [4]. These capacities are as per the following:

- Challenging diseases and sickness.
- Detach poisons (harms, for example, liquor, from the body.
- Managing cholesterol levels.
- Helping blood cluster.
- Releasing bile, a fluid that separates fats and helps assimilation.

Liver infections are among the fundamental origin of death around the globe. It is very essential to know the exact status

of the development in location of disease [11]. The improvement of clinical image will be most frequently used to achieve secure data with respect to the human body in clinical system will be called as abdominal or stomach CT scan. The CT check is not a efficient imaging policy because it uses X-beam and computer based improvements to generate a very simple and clear clinical pictures. The overall information about the liver and its related disease can be accomplished by the standard CT-scan. The abdominal CT scan has several advantages such as, accomplished radiologist can analyze numerous reasons for stomach torment with extremely high precision, empowering quicker treatment and regularly killing the requirement for extra, more intrusive analytic techniques. There are two different approaches to determine the liver related area in the stomach image [12]. The first one is determination of liver disease image with help of ultra sound and computerized tomography (CT) scan image. The subsequent technique is attractive reverberation imaging (MRI), which is a clinical imaging philosophy utilized alive and well photos of the presence systems and the physiological methodologies of the body. X-shaft scanners utilize solid engaging fields, charming field grades, and radio waves to make photographs of the organs in the body.

Liver cancer is one of the main source of harmful demise around the world. Much examination has been done over the past few decades to look for reasonable intercessions and fixes [13]. Along with the improvement of clinical image handling procedures, a lot of examination work focused on PC helped liver disease conclusion and medical procedure arranging is propelled, for example, programmed liver cancer growth discovery, liver volume estimation, and medical procedure arranging of intercessions as tumor resection, insignificant obtrusive medical procedure [2]. Among every one of these investigations, the basic step is consistently the partition of liver image. It consists of several methodologies to manage portray the liver shapes from images of CT scan with a modified method, for instance, dynamic shape an level set based techniques. This level set process is preferably applied to image division. This technique can able to reduce the cost of the computation based on various levels. Here the image of the liver generally have pixels in the mode of 512×512 and the liver can be transferred from this particular image with help of a better pattern called zero level set. The image segmentation process is done in repeat manner. In this way the image of liver can be detected well with help of abdominal CT scan [5].

II. LITERATURE SURVEY

The liver is one of the most significant and biggest organs in the body, which separates unfamiliar substances or poisons, particularly from the gut [6]. It gauges 1 to 1.5 kg and speaking to 1.5 to 2.5% of the fit weight (Hyder et al., 2013). It is made up parenchyma cells (hepatocytes) and basically four unique kinds of non parenchymal cells to be specified based on liver related execution cells [14]. The spleen is after the liver as the second most as often as possible harmed organ following abdominal injury, happening in 32% of abdominal wounds. Splenic wounds regularly are seen in dull abdominal injury, for example, in bike mishaps, attacks, tumble from stature, and sports. During the previous two decades, significant changes in the administration of splenic wounds have happened. Customarily, operative management (OM) was the norm for patients with splenic injury. When the spleen has been prepared, a choice must be made with respect to splenectomy or splenic rescue methodology (work splenorrhaphy, incomplete resection, glue and additionally coagulation procedures). Because of the expanded danger of overpowering contaminations, specifically deadly postsplenectomy sepsis, a pattern from splenectomy toward splenic protection has risen [7]. Presently, nonoperative administration (NOM) of splenic injury is the most wellknown administration procedure in hemodynamically stable patients . NOM can be separated as observation (OBS) or angiography and embolization. Observational administration includes admission to a unit with checking of fundamental signs, exacting bed rest, visit observing of red platelet tally, and sequential abdominal assessments. Improved imaging methods and advances in interventional radiology have assisted with separating patients who can be watched versus the individuals who need AE. Though, the ideal patient determination is as yet a matter of discussion and the job of CT and angio-embolization has not yet completely developed [8]. The reason for this paper was to audit the current writing relating to the finding and transcatheter treatment of horrible splenic wounds.

Medical coverage specialists demand logical imaging for their patients. This can be more useful to get information about treatment development, status of illness and also can able to convey the invisible infections of the patient. The CT scan was the most used technique used in various well known countries such as Canada and America for better performance and accuracy of the liver image [15]. In addition to this there are two other approaches are available for better scan they are MRI and ultrasound. Figuring out which indicative imaging test a patient must requires the alluding therapeutic administrations capable to think about elements, for instance, diagnostic exactness, cost, and patient wellbeing. For CT evaluations, one basic zone of eagerness of patient security is the peril for radiation prompted malignancy [9]. During CT assessments, cells are changed by the radiation which may make these uncovered cells structure into perilous advancement improvement. The risk of perilous advancement can, in like manner, be given to substitutions of the patient if the changed cells are in zones like the patient's balls. The center filter is a non-direct mechanized isolating strategy routinely used to isolate commotion from a picture or sign. Such clatter decline is a common pre-dealing with a venture to improve the eventual outcomes of later planning (for example, edge area on a

picture). A median filter is commonly used in cutting edge picture taking care of considering the way that, under explicit conditions, it ensures edges while isolating clamor, also having applications in signal preparing [16]. In this filter, the entry of signs can achieve by area. This area is then replaced by each partition with the help of a related median of the beside partitions or divisions. Here the window which represents neighbors of median can able to change the region by entry [10]. For one-dimensional sign, the best plenary window is just the fundamental very few going previously and following areas, while for two-dimensional information, the window must incorporate all passages inside a given sweep or ellipsoidal district (for example, the median filter is definitely not a divisible filter). So the detection of liver disease area (DLDA) with great reliability and accuracy using abdominal CT scan will be achieved by the adaptive filter.

III. DLDA USING ADAPTIVE FILTER

The primary motivation behind this examination is to explore which characteristics are significant for the compelling conclusion of liver issues by playing out the Artificial Intelligence approach dependent on the blend of Stability Selection and Random Forest strategies. So as to produce more exactness, the data set was adjusted by using the Random Under-Sampling strategy. To detect liver-affected areas, a technique called liver segmentation will be used. This technique can be utilizing disintegration and expansion for initial processing. The image has been separated by watershed to manage the liver district. Picture results will be dictated by a twofold edge. The framework used was portrayed evidently in the square chart as showed up in Fig. 1.

The Abdominal CT-Scan Image can be capable of performing gaster, liver, nerve bladder, pancreas, stomachrelated structure, and kidney wounds on to see vascular framework with more detail. A stomach CT Scan can give information about the liver through a standard CT-Scan of the waist. Abdominal CT scans are utilized when a specialist presumes that something may not be right in the stomach region; however, they can't discover enough data through a physical test or lab tests. The various causes for Abdominal CT scan include:

- Stomach torment
- A mass in your midsection that you can feel
- Stones of the kidney (to check for size and region of the stones)
- Unexplained weight decrease
- Contaminations, for example, a ruptured appendix
- To check for intestinal hindrance
- Aggravation of the digestion tracts, for example, Crohn's sickness
- Wounds following injury
- Late disease determination.

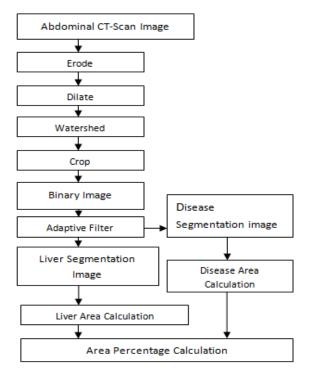

Fig. 1 The block diagram representation of the algorithm.

Disintegrate and extend technique is utilized in the hidden planning step. The working rule of separate is to expel the article's component makes a smaller worth depends upon the part utilized. At that point, enlarge has a capacity to separate every component and interface with various components by restoring the worth that can be expelled in the past method. The two scan methods, such as dilate and erode, are created by the equivalent picture. A watershed is a domain of land that exhausts all the streams and precipitation to an average outlet, for instance, the overflowing of an archive, the mouth of an inlet, or any point along a stream channel. Since a watershed is a zone that channels to a common stream, one of its standard limits is to by chance store and transport water from the land surface to the water body and finally (for most watersheds) forward to the ocean, during the time spent division utilizing watershed change calculation to section liver zone. The initial step of watershed change calculation is making an imprint specific region that will be divided. This investigation was utilizing marks on specific zones. The first mark zone comprises liver territory. Furthermore, the second imprint zone comprises the non-liver zone. Here the area of the liver can be separated by means of two regions, such as the liver region and non-liver. This picture shows the different outcomes of watershed functions.

During the stage of the crop, the derived image from the image partition and should be cropped according to our requirements. During this operation, the resultant output is an area of a liver. The RGB (red-green-blue) conspire one mainstream method of speaking to shading in the PC. In RGB, each color is characterized as a specific blend of unadulterated red, green, and blue light. To change over RGB into the dark, basically need to take the type of three pictures. Since it's an RGB picture, so it recommends that fuses r with g with b and from there on confines it by 3 to get your ideal grayscale picture. In the grayscale picture, the significant shadings spoke to by methods for dull shades.

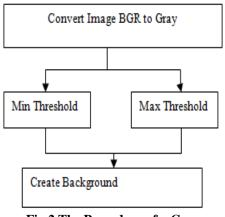

Fig.2 The Procedure of a Crop

The twofold picture comprises of two picture esteems. Coming about the stage, the postponed result of picture division will be crop. In this development, the yield is liver locale. The strategies will be clarified in Fig. 2 explains the aftereffect of cutting activities. The RGB (red-green-blue) think-up is one standard procedure for tending to hide in the PC. In RGB, each tone is portrayed as a specific blend of unadulterated red, green, and blue light. To change over RGB into faint, fundamentally need to take the common of three pictures. Since it's an RGB picture, so it proposes that it consolidates r with g with b and a brief timeframe later isolates it by 3 to get your ideal dark scale picture. Coming about to cutting picture measure, the outcome picture will be changed over into equal picture changed. To simplify it to choose the locale that has been disconnected joins considering pixels can be used, so in this improvement, the divided zone will have white masking (255, 255, 255) and for various things will have dull covering up (0, 0, 0). In this evaluation, we used edge combined changed with the least appraisal of 150 and the most critical appraisal of 255. The binary pictures are pictures whose pixels have only two distinctive force levels. They regularly appear as high complexity. Numerically, the two characteristics are every now and again 0 for dull, and either 1 or 255 for white. These images are consistently conveyed by thresholding a grayscale or concealing picture in order to disconnect a thing in the picture from the foundation. The shade of the thing (regularly white) is considered as the closer view concealing. The rest (typically dim) is considered as the shade of the foundation. In light of the picture, which is to be thresholding, this furthest point might be changed, in which case the thing has appeared with 0, and the foundation is with a non-zero worth.

For the most part, it has two edges esteems, for example, least edge and greatest limit.

An adaptive filter was comprising of filter and transfer function. It consists of several factors, and by using these factors, it can be possible to get better improvement in the calculation. The adaptive filters use very straightforward approaches for calculations, and more ever, all the digital filters are popular and advanced filters. These filters are essential for different applications and, for this purpose, the ideal processing operations. These filters can use feedback to form a closed loop. This feedback is used to correct the error signal to solve the transfer function. Finally, the area to be calculated for liver disease will consist of two regions such as the liver region and its related disease region. These two regions are calculated based on the pixel. The non-zero pixel will be useful for the measurement of the disease area of the liver. The area measured by using these parameters will give better efficiency. So the area of liver disease can be determined by using an abdominal CT scan and adaptive filter.

IV. RESULTS AND DISCUSSION

By using Medical Image Process and different medical applications, we can find out the Liver health disorders and diagnosis the process. The salt and pepper noise approach is used to identify the Image quality by removing the noise of the image, and we can also predict the depth of the effected area of that particular results based and also clear CT sacn image with the picto graphical representation of the Image processing by showing the difference between fatty and not fatty Liver diseases using the different adaptive filters and speckle methods. In this, we are discussing the fatty and non -fatty alcoholic livers based on the results which we got from abdominal CT scan images as well as the prediction prior indications of the liver effected area. Using the adaptive filters for liver segmentation approaches that we can use to find out the effected area calculation and depth of the area percentage calculation

A bulk of samples(1 to 200) for tumor and typical tissues were dissected in our investigation. The examples are arranged under ordinary also, a tumor from various sublocales. In Figure 3, the exactness is appeared as Normal, and the number of noise removal has appeared as fatty samples. The quantity of datasets increments from 1 to 100. The Random forest is the noval method for speckle filters to the classifier shows the most elevated exactness while contrasting and DLDA and Abdominal CT scan Images since we have the different classifiers changes over the final classifiers into the preectio of tumor or miliginant. Then again, the DLDA adaptive classifier shows minimal precision, as it figures a singular co-difference network for each class, while though DLDA has the regular co-difference lattice for all classes. The computational time is the Y-beam machines to make cross-sectional images, and a number of

datasets are the X- Image for test sets. The classification methods to define and help to predict the results based on the method that we used to get the result of the Novelty classifier show the most elevated computational time while DLDA and Speckled filters show the comparable time. The higher computational season of AdaBoost is because of the re-weightage of the preparation tests to convert the classifier into a solid one.

At unenhanced CT, the typical liver has marginally more prominent constriction than the spleen and blood, and intrahepatic vessels apparent are as generally hypoattenuating structures. The greasy liver can be analyzed if the weakening of the liver is in any event 10 HU, not exactly that of the spleen or if the constriction of the liver is under 40 HU. In serious instances of the greasy liver, intrahepatic vessels may seem hyperattenuating compared with the fat-containing liver tissue. Other CT rules have been upheld. Ricci et al., for instance, estimated the liver-to-spleen weakening proportion and deciphered a proportion of under 1 as demonstrative of the greasy liver. This gathering additionally evaluated liver fat by performing unenhanced CT related to committed fat alignment ghosts. In contrast material-improved CT, the examination of liver and spleen constriction esteems isn't as solid for the finding of the greasy liver, since contrasts between the presence of the liver and that of the spleen rely upon timing and method and in light of the fact that there is cover among typical and unusual weakening worth reaches. The effected liver can be analyzed at contrast-upgraded CT if outright constriction is under 40 HU, yet this edge has restricted affectability

Figure (3) shows the comparison of normal liver and fatty liver disease detection. Here it can observe that the entire three images are divided for each normal liver and fatty liver. Figure (4) shows the original CT scan image of liver disease. A modernized tomography examination (CT or CAT filter) utilizes PCs and pivoting X-beam machines to make crosssectional pictures of the body.



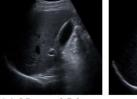

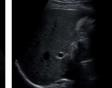

(a) Normal Liver

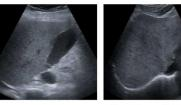

(b) Fatty Liver Fig.3 Normal Liver and Fatty Liver

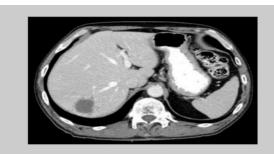

Fig.4 Original CT scan Image

The below figure (5) shows the CT scan image with salt & pepper noise. From this, it can observe that the liver disease detection detects the noise that is obtained.

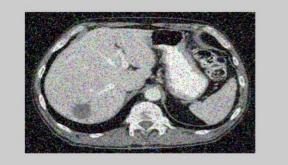

Fig.5 CT scan Image with salt and Pepper Noise

The below figure (6) shows the output image. In this, it can observe that the detection of liver disease is filtered and gives effective output.

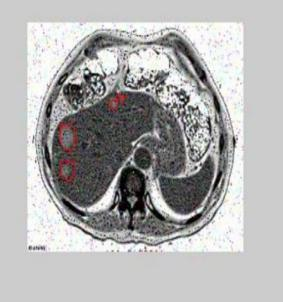

Fig.6 Final Output Image

VI. CONCLUSIONS

The abdominal CT scan technique has generated images of organs with better quality and accuracy than the conventional x-ray photo method. The abdominal CT (computerized tomography) scan was used to identify the liver disease. The liver disease can be detected with the help of an abdominal CT scan automatically. To generate liver locations in the segmentation method, an algorithm called watershed transform has used. Liver segmentation was a very useful technique in computer-based liver disease diagnosis as well as in surgery planning. The image quality of the abdominal CT scan was effectively enhanced by using an adaptive filter. The adaptive filter has decreased the radiation of the patient. Finally, the percentage of the affected liver area has been determined by using calculations. The liver affected or disease area has been used as radiology in the analysis of doctors. The watershed method using an adaptive filter was used for the detection of liver disease using an abdominal CT scan.

REFERENCES

- G. R. Jothilakshmi, Rubina R, V Rajendran, and Dr. Y. Sreenivasa Varma., A Literature Study on Detecting Gall Bladder's Wall Thickness for Finding Early Abnormalities utilizing Ultrasonic Images, 10(7) (2019).
- [2] R. Sigit, R. Wulandari, and S. Wardhana., Programmed cellular breakdown in the lungs discovery utilizing shading histogram computation, International Electronics Symposium on Knowledge Creation and Intelligent Computing (IES-KCIC), Surabaya, (2017) 120-126.
- [3] R. Foale et al., Clinical Image Segmentation Based on the Watersheds and Regions Merging, third International Conference on Information Science and Control Engineering, (2016).
- [4] S. Sangewar, M. Lawankar, S. Gugulothu., Division of Liver utilizing Marker Watershed Transform Algorithm for CT Scan Images, International Conference on Communication and Signal Processing, India, (2016).
- [5] G.R.Jothilakshmi, R.JebaChristilda, Arun Raaza., Extricating Region of Interest utilizing Distinct Block Processing Method In Sonomammogram Images, IEEE International Conference on Computer, Communication, and Signal Processing (ICCCSP-2017).
- [6] T. Harsono, A. Radhiyah, and R. Sigit., Examination investigation of Gaussian and histogram evening out the channel on dental radiograph division for marking dental radiograph, International Conference on Knowledge Creation and Intelligent Computing (KCIC), Manado, (2016) 253-258.
- [7] Jayanthi. M., Relative Study of Different Techniques Used for clinical picture Segmentation of Liver from Abdominal CT Scan, (2016). IEEE meeting.
- [8] M. Abdelbaset Ali, G. Ismail Sayed, T. Gaber, An Ella Hassanien and V Snasel4., A Hybrid Segmentation Approach Based on Neutrosophic Sets and Modified Watershed: A Case of Abdominal CT Liver Parenchyma, (2015) IEEE Transactions on Medical Imaging.
- [9] M Abd Elfattah, A Mostafa, A Fouad, A. Ella Hassanien, H. Hefny, T. Kim., District Growing Segmentation with Iterative K-implies For CT Liver Images, fourth International Conference on Advanced Information Technology and Sensor Application, (2015).
- [10] C. Couprie, L. Grady, L. Najman, and H. Talbot., Force watershed: A bringing together diagram based streamlining structure, IEEE Trans. Example Anal. Mach. Intell., 33(7) (2011) 1384–1399.

- [11] C. Li, C. Xu, C. Gui, and M.D. Fox., Distance Regularized Level Set Evolution and its Application to Image Segmentation, IEEE Trans. Picture Process, 19 (2010) 3243-3254. doi: 10.1109/TIP.2010.2069690.
- [12] T. Heimann, B. van Ginneken, M.A. Styner, et al., Examination and assessment of strategies for liver division from CT datasets, IEEE Trans. Medications, 28 (2009). 1251-1265, doi:10.1109/TMI.2009.2013851.
- [13] C. Wu., Ultrasonographic assessment of gateway hypertension and liver cirrhosis, J. Medications. Ultrasound, 16(3) (2008) 188–193.
- [14] Borgen L, Ostensen H, Stranden E, Olerud HM, Gudmundsen TE., Move in imaging modalities of the spine through 25 years and its effect on understanding ionizing radiation portions. Eur J Radiol, 60(1) (2006)115-9.
 S. Nassir., Picture Segmentation Based On Watershed And Edge

Detection Techniques, The International Arab Journal Of International Technology, 3(2) (2006).

- [15] S.J. Lim, Y.Y. Jeong, and Y.S. Ho., Programmed liver division for volume estimation in CT pictures," J. Vis. Commun. Picture R., 17 (2006) 860-875. doi: 10.1016/j.jvcir.2005.07.001.
- [16] W. Yeh, Y. Jeng, C. Li, P. Lee, and P. Li., Liver fibrosis grade grouping with b-mode ultrasound, Ultrasound Med. Biol., 29 (2003) 1229–1235.
- [17] P. Meer D. Comaniciu., Mean move: A strong methodology toward highlight space examination, IEEE Trans. PAMI, 24(5) (2002) 603– 619.
- [18] J.A. Sethian., Level set strategies and quick walking techniques .Cambridge: Cambridge University Press, (1999).
- [19] L. Wang, X. Zhou, Y. Xing, M. Yang, and C. Zhang., Clustering ecg heartbeat using improved semi-supervised affinity propagation, IET Software, 11(5) (2017) 207–213.
- [20] T. Hirasawa, K. Aoyama, T. Tanimoto, S. Ishihara, S. Shichijo, T. Ozawa, et al., Application of artificial intelligence using a convolutional neural network for detecting gastric cancer in endoscopic images", Gastric Cancer, 21 (2018) 653-660.
- [21] M. Misawa S. Kudo, Y. Mori, T. Cho, S. Kataoka, A. Yamauchi, et al., Artificial intelligence-assisted polyp detection for colonoscopy: initial experience, Gastroenterology, 154 (2018) 2027-2029.
- [22] Shering, Stephen G., Frances Sherry, Enda W. McDermott, Niall J. O'Higgins, and Michael J. Duffy., Preoperative CA 153 concentrations predict outcome of patients with breast carcinoma.Cancer 83, 12 (1998)2521-2527.
- [23] I. Chingovska, A. Anjos, and S. Marcel., On the effectiveness of local binary patterns in face anti-spoo_ng, in Proc. Int. Conf. Biometrics Special Interest Group (BIOSIG), (2012) 1-7.
- [24] G. Valdes, T. D. Solberg, M. Heskel, L. Ungar, and C. B. S. II., Using machine learning to predict radiation pneumonitis in patients with stage I non-small cell lung cancer treated with stereotactic body radiation therapy, Phys. Med. Biol., 61(16) (2016) 6105.
- [25] X. Zhen et al., Deep convolutional neural network with transfer learning for rectum toxicity prediction in cervical cancer radiotherapy: a feasibility study, Phys. Med. Biol., 62(21) (2017) 8246.
- [26] T. Semwal, P. Yenigalla, G. Mathur, and S. B. Nair., A practitioners' guide to transfer learning for text classification using convolutionalneural networks, in Proceedings of the SIAM International Conference on Data Mining, SDM, (2018) 513–521.
- [27] P. Rajpurkar, J. Irvin, K. Zhu, B. Yang, H. Mehta, T. Duan, D. Ding A. Bagul, C. Langlotz, K. Shpanskaya, M. P. Lungren, and A. Y. Ng., Chexnet: Radiologist-level pneumonia detection on chest x-rays with deep learning, CoRR, vol. abs/1711.05225, (2017).